

Master Turnitin

Histopathological Profile of Rats (*Rattus norvegicus*) with Collagen-Type II Rheumatoid Arthritis and treated with Pursla...

  2025

  Paper 2025

  Universitas Muslim Indonesia

Document Details

Submission ID

trn:oid:::1:3291325814

Submission Date

Jul 7, 2025, 10:46 AM GMT+8

Download Date

Jul 7, 2025, 10:53 AM GMT+8

File Name

20240701_Artikel_Publikasi_TNJPR_Ira_Asmaliani.pdf

File Size

378.2 KB

4 Pages

3,339 Words

19,029 Characters

11% Overall Similarity

The combined total of all matches, including overlapping sources, for each database.

Filtered from the Report

- Bibliography
- Quoted Text
- Cited Text
- Small Matches (less than 16 words)

Exclusions

- 9 Excluded Sources

Match Groups

-   **8** Not Cited or Quoted 11%
Matches with neither in-text citation nor quotation marks
-   **0** Missing Quotations 0%
Matches that are still very similar to source material
-   **0** Missing Citation 0%
Matches that have quotation marks, but no in-text citation
-   **0** Cited and Quoted 0%
Matches with in-text citation present, but no quotation marks

Top Sources

- 10%   Internet sources
- 4%   Publications
- 8%   Submitted works (Student Papers)

Integrity Flags

0 Integrity Flags for Review

No suspicious text manipulations found.

Our system's algorithms look deeply at a document for any inconsistencies that would set it apart from a normal submission. If we notice something strange, we flag it for you to review.

A Flag is not necessarily an indicator of a problem. However, we'd recommend you focus your attention there for further review.

Match Groups

- 8** Not Cited or Quoted 11%
Matches with neither in-text citation nor quotation marks
- 0** Missing Quotations 0%
Matches that are still very similar to source material
- 0** Missing Citation 0%
Matches that have quotation marks, but no in-text citation
- 0** Cited and Quoted 0%
Matches with in-text citation present, but no quotation marks

Top Sources

- 10% Internet sources
- 4% Publications
- 8% Submitted works (Student Papers)

Top Sources

The sources with the highest number of matches within the submission. Overlapping sources will not be displayed.

1	Student papers		
	Syiah Kuala University		3%
2	Internet		
	eprints.covenantuniversity.edu.ng		2%
3	Student papers		
	Sultan Agung Islamic University		2%
4	Internet		
	www.scholarsresearchlibrary.com		1%
5	Publication		
	Afirah Khairunnisa S Limba, Ida Royani, Achmad Harun Muchsin, Irna Diyana Kart...		1%
6	Publication		
	Elhaik Goldman, Shirin, Shahar Dotan, Amir Talias, Amit Lilo, Shalhevet Azriel, Ita...		<1%

Tropical Journal of Natural Product Research

Available online at <https://www.tjnpr.org>

Short Communication

Histopathological Profile of Rats (*Rattus norvegicus*) with Collagen-Type II Rheumatoid Arthritis and treated with Purslane Tea (*Portulaca oleracea* Linn.)

Ira Asmaliani¹, Bayu Putra², Andi Emelda³, Rizqi N. Azizah^{4*}
¹Department of Pharmacology, Faculty of Pharmacy, Universitas Muslim Indonesia, Makassar, Indonesia

²Department of Pharmacology, Faculty of Pharmacy, Universitas Muslim Indonesia, Makassar, Indonesia ³Department of Pharmacology, Faculty of Pharmacy, Universitas Muslim Indonesia, Makassar, Indonesia ⁴Department of Pharmacology, Faculty of Pharmacy, Universitas Muslim Indonesia, Makassar, Indonesia

ARTICLE INFO

Article history:

Received: 16 January 2024

Revised: 22 February 2024

Accepted: 02 June 2024

Published online: 01 July 2024

ABSTRACT

Rheumatoid arthritis (RA) is an autoimmune disease characterized by chronic inflammation and can be treated with drugs such as methotrexate. However, the use of this drug can cause severe adverse effects. The development of herbal medicines has become an alternative therapy for treating rheumatoid arthritis. Purslane (*Portulaca oleracea* L.) is one of the plants that can treat RA, which contains saponins, flavonoids, omega-3 fatty acids, and phenolic acids. Purslane has been widely developed into herbal tea. This study aimed to determine the effect of purslane tea on the histopathological change of the rat's joint (*Rattus norvegicus*) with rheumatoid arthritis. This test uses the collagen-induced arthritis (CIA) method. This method was carried out by inducing bovine type II collagen emulsified with Complete Freund's Adjuvant (CFA) as an immunization phase and with Incomplete Freund's Adjuvant (IFA) as a booster phase in the tail of the rats. This study consisted of 3 groups: sodium CMC (control group), methylprednisolone (control positive), and the purslane tea group. Parameters were observed in the histopathological analysis of the rats' joints. The results of the histopathological analysis showed that purslane tea influences the prevention of synovial joint damage by inhibiting joint erosion and pannus formation in the synovial joints of rheumatoid arthritis rats. The study concludes that purslane tea is an effective and alternative medicine for treating rheumatoid arthritis.

Keywords: *Portulaca oleracea* L, Rheumatoid arthritis, Collagen Induced Arthritis, Purslane Tea, Rats

Introduction

The term arthritis refers to a disease with clinical manifestations such as swelling, pain, redness, and joint and connective tissue damage. Rheumatoid arthritis (RA) is a chronic systemic inflammatory disorder characterized by polyarthritis, which has the potential to deform extra-articular joints.^{2,3} According to the WHO, the incidence of RA in 2019 reached 18 million of the world's population. Around 70% of patients are women, and 55% are older than 55.¹ According to Riskesdas (2018), the number of rheumatoid arthritis patients in Indonesia reached 7.30%.⁴ This situation explains the lack of knowledge among Indonesian people, especially patients, to know more deeply about rheumatoid arthritis.^{1,4} RA disease attacks the joints systemically and causes joint deformity if not treated. The Arthritis Foundation (AF) states that drugs that can treat arthritis are anti-inflammatory drugs, NSAIDs, corticosteroids, and DMARDs (disease-modifying anti-rheumatic drugs).⁵

NSAID-class medications are reserved for the treatment of rheumatoid arthritis symptoms. Cautious usage is advised due to the potential for severe adverse effects, including gastrointestinal bleeding.³ Side effects of corticosteroid use include increasing blood pressure and sugar levels and can cause bone loss.⁶ In addition to corticosteroids and anti-inflammatory drugs, prolonged use of DMARD drugs may result in moderate to severe adverse effects, including stomatitis, headache, rash, dyspepsia, nausea and vomiting, diarrhea, and abdominal pain. Severe adverse effects encompass vision impairments, liver function disorders, renal dysfunctions, reduced red blood cell production, and baldness.^{3,6} The extensive array of adverse effects linked to pharmaceutical interventions for rheumatoid arthritis has prompted scientists to explore botanical remedies as potential alternatives. Numerous investigations have been undertaken to identify safer and more effective options for traditional rheumatoid arthritis treatments. As demonstrated by histopathological change, jackfruit leaf extract can treat rheumatoid arthritis by repairing collagen-induced injuries to the leg joints of rats.⁷ An additional viable botanical specimen is purslane, composed of chemical compounds that impart biological activity, including flavonoids, phenolic acids, and carotenoids.⁸ A chemical constituent, specifically flavonoids, has been recognized for its anti-inflammatory properties through the inhibition of the cyclooxygenase enzyme, which consequently impedes prostaglandin formation.⁹ Purslane has been documented to possess pharmacological properties, including antithrombotic¹⁰, anti-inflammatory^{11,12}, antioxidant, and antidiabetic effects.¹³ An additional study demonstrated that purslane ethanol extract inhibits the progression of rheumatoid arthritis.¹⁴ Due to the numerous health advantages of the purslane plant, micro, small, and medium enterprise traders have begun cultivating it as an

*Corresponding author. E mail: rizqi.azizah@umi.ac.id
Tel: +6281241297300

Citation: Asmaliani, I, Putra, B, Emelda, A, Azizah RN. Phytochemical and Histopathological Profile of Rats (*Rattus norvegicus*) with Collagen-Type II Rheumatoid Arthritis and treated with Purslane Tea (*Portulaca oleracea* Linn.). Trop J Nat Prod Res. 2024; 8(6): 7526-7529. <https://doi.org/10.26538/tjnpr/v8i6.30>

Official Journal of Natural Product Research Group, Faculty of Pharmacy, University of Benin, Benin City, Nigeria

herbal tea. Utilizing purslane tea is simpler and more effective than using it in extract form. People brew tea with heated water to extract the active compounds from the purslane plant. This study aimed to explore the potential anti-rheumatoid properties of purslane tea in collagen-induced arthritis in rats.

Materials and Methods

Materials

The purslane sample was collected during field research in Makassar, South Sulawesi, Indonesia. The herb was identified at the Faculty of Pharmacy, Natural Product Laboratory, Universitas Muslim Indonesia (UMI), Makassar, Indonesia. Sodium carboxymethyl cellulose (Sodium CMC), buffered Formalin, Chloroform, EDTA, and Sodium Chloride 0.9% were acquired from CV. Sumber Rejeki, Makassar, Indonesia.

Ethical approval was obtained from the Universitas Muslim Indonesia Ethics Committee (UMI) with reference number UMI012208488.

Methods

Preparation of plant samples

Purslane tea (*Portulaca oleracea* L.) was prepared using 50 g of purslane herbs that were chopped into small pieces. Subsequently, the sample was dried in an oven until the desired state of dryness was achieved, resulting in the formation of dried herbs. The dried herbs were pulverized into a fine powder. The powder sample (1.5 g) was then immersed in 200 mL of water. The recommended dose of purslane tea is 7.5 g/L.¹⁵

Preparation of collagen emulsion

The source of the Type II collagen was Chondrex, Inc. The collagen emulsion was created by combining bovine type II collagen with complete Freund's adjuvant (CFA) in a 1:1 ratio. This mixture was then homogenized and used for immunization. Type II collagen was emulsified with incomplete Freund's adjuvant (IFA) in a 1:1 ratio for the booster.¹⁶

Anti-rheumatoid arthritis effect by collagen-induced arthritis (CIA)

Wistar female rats were separated into three groups: As the control group, sodium carboxymethyl cellulose (0.3%) was administered to Group 1. Group 2 received methylprednisolone at a dose of 0.41 mg/kg BW, and Group 3 was administered purslane tea at a dose of 7.5 g/L. A collagen-induced arthritis (CIA) model was utilized to generate an animal arthritis model. As part of the immunization phase, collagen emulsion was administered to the base of rats' tails on day 1. Additionally, on day 7, rats were administered emulsified collagen as a booster phase at an area 1-2 cm below the injection site of immunization, specifically at the base of the tail. The experiment indicates that the most severe stage of arthritis occurs on day 21, and treatment can be initiated from that point until day 25.

Histopathological assay of rheumatoid arthritis rats

All of the rats were sacrificed under chloroform anesthesia on day 26 post-induction. The left legs of the experimental animals were surgically removed, immobilized, and washed with 0.9% sodium chloride to remove blood following surgery. After placing the limb joints of the rats in a pot, they were soaked for 24 hours in a 10% buffered formalin solution before being labeled.²³ Fixation serves to preserve cell and matrix structure, prevent tissue decomposition, and intensify subsequent staining.¹⁷ Afterward, EDTA liquid was used to decalcify the bones for two weeks or until they became pliable. This process softens the organ, thereby facilitating the cutting process. Dehydration and clarification were subsequently performed, followed by infiltration and embedding, and tissue blocks were then cut.¹⁸ The cutting results were then transferred using a brush into warm water at 38-40°C to unfold the creases and smooth out delicate wrinkles. The ensuing flawlessly taut incision was captured using a glass object. The chosen pieces were dehydrated and positioned on a heated surface at a temperature of 38-40°C until they became

completely dry. Subsequently, the preparations were stored in an incubator at a temperature range of 38-40°C, after which they were prepared for staining using Hematoxylin-Eosin.¹⁸ Subsequently, a histological examination was conducted on the rat's leg joint tissue using a light microscope set at a magnification of 400x to observe any alterations in the joint tissue.^{17,18}

Result and Discussion

Purslane is an herbaceous plant that contains numerous compounds. It contains high levels of potassium, magnesium, calcium, and omega-3 fatty acids.¹⁹ It also contains secondary metabolites such as flavonoids, phenolic acids, and carotenoids. Purslane has anti-inflammatory,^{11,12} anti-hyperlipidemic,²⁶ immunomodulatory²⁵, anti-cancer, and antioxidant properties.²⁰ It is also effective in treating obesity.^{8,20,24} This study examined the histological changes in the leg joints of rats with rheumatoid arthritis who were administered purslane tea. Observation of histopathological images is one of the measures used to determine the extent of damage caused by Collagen-induced arthritis (CIA) in rats.

The CIA method has advantages over other methods. It is more potent in demonstrating the success of modeling RA disease in rats. This method produces polyarthritis, characterized by cartilage damage associated with immune complex deposits on the articular surface, inflammation of inflammatory cells, proliferation of synovial membranes, and even erosion of joints.¹⁶ These methods present an arthritic state that is more like the arthritic state in humans. The histopathological change of the leg joints of rheumatoid arthritis rats induced by CIA and after being treated with purslane tea was observed using the hematoxylin-eosin (HE) staining technique, as shown in Figures 1-3. Figure 1 depicts the histopathological changes observed in the leg joints of rheumatoid arthritis rats administered 0.3% Na CMC orally (group 1). In this group, several synovial joint damages occurred, including inflammatory infiltration (red arrow), joint surface erosion (green arrow), and pannus development (yellow arrow). The presence of pannus and joint erosion indicates efficacy in modeling rheumatoid arthritis illness in rats using the CIA approach.¹⁶ This is consistent with previous studies indicating that the CIA technique generated inflammatory cell infiltration, pannus development on the synovial membrane, and cartilage erosion.⁷ Figure 2 depicts the histopathological changes in the leg joints of rheumatoid arthritis rats that received methylprednisolone orally. In Figure 2, there was no joint erosion or inflammatory cell infiltration, and the synovium cells were still healthy. This demonstrated that the rats' joints improved after being treated with methylprednisolone. These findings suggest that methylprednisolone effectively improves the histopathological alteration in the rat's joints. This medication is intended to treat rheumatoid arthritis.²² Methylprednisolone is an anti-inflammatory corticosteroid that inhibits the synthesis of arachidonic acid by phospholipids, preventing prostaglandins and leukotrienes from forming and releasing inflammatory mediators. It also reduces vascular permeability in areas of inflammation.^{2,3,22} Also, figure 3 depicts the histopathological changes in the leg joints of rheumatoid arthritis rats that were administered purslane tea. The figure shows multiple damages, including inflammatory cell infiltration (red arrow) and synovial membrane hypertrophy (blue arrow), but no pannus development. Chronic inflammation induces hypertrophy and proliferation of the synovial membrane, resulting in pannus. Pannus is caused by the thickening of the synovium, which is bordered by granular tissue.^{2,16,22} Although it did not completely cure the damage to the rats' joints, purslane tea therapy effectively prevented pannus development. This finding is consistent with previous research, demonstrating that purslane ethanol extract can effectively treat rheumatoid arthritis in rats.¹⁴ Purslane samples with higher concentrations of active substances exhibit enhanced anti-inflammatory activity and efficacy in treating rheumatoid arthritis in rats. This indicates that the active substance at the administered dose can rectify the histopathological alterations in the joints of the rats. It is hypothesized that the anti-rheumatoid arthritis properties of purslane ethanol extract are attributable to its phytochemical constituents, including saponins, flavonoids, omega-3 fatty acids, and phenolic

acids.^{8,21} The anti-inflammatory properties of flavonoids are attributed to their ability to inhibit the cyclooxygenase enzyme, which prevents the synthesis of prostaglandins.^{9,14} While purslane tea does not entirely restore joint injury in rats with rheumatoid arthritis, it can prevent the development of pannus and may be utilized as an alternative treatment for rheumatoid arthritis.

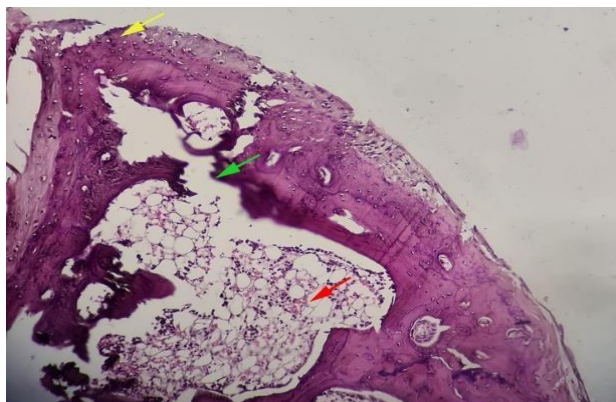

Figure 1: Histopathological changes were observed in the leg joints of rheumatoid arthritis rats given 0.3% Sodium CMC orally (group 1). H&E at x400 magnification. In this group, multiple synovial joint damages occurred. The red arrow showed inflammatory infiltration, the green arrow indicated joint surface erosion, and the yellow arrow showed pannus development.

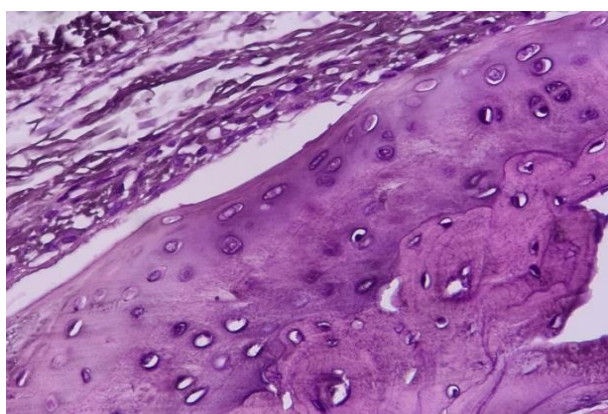

Figure 2: Histopathological changes were observed in the leg joints of rheumatoid arthritis rats given methylprednisolone (group 2). H&E at x400 magnification. In Figure 2, there was no joint erosion or inflammatory cell infiltration, and the synovium cells remained healthy.

Conclusion

Based on the histopathological analysis, it can be inferred that purslane tea has a preventive impact on synovial joint damage in rheumatoid arthritis rats by reducing joint erosion and pannus development in the synovial joints.

Conflict of Interest

The authors declare no conflict of interest.

Authors' Declaration

The authors hereby declare that the work presented in this article is original and that any liability for claims relating to the content of this article will be borne by them.

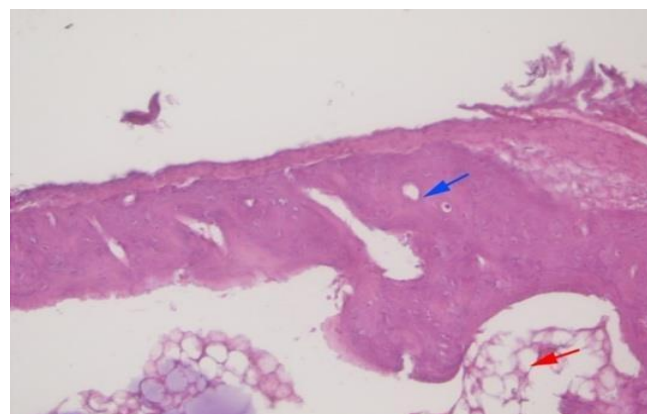

Figure 3: Histopathological changes were observed in the leg joints of rheumatoid arthritis rats given purslane tea (group 3). H&E at x400 magnification. Figure 3 shows multiple damages, including the red arrow indicating inflammatory cell infiltration and the blue arrow indicating synovial membrane hypertrophy, but there was no pannus development.

Acknowledgments

The Research Team would also like to thank the Rector of Universitas Muslim Indonesia (UMI) and the Resource Research and Development Department of UMI (LP2S) for their research funding support and significant contributions to this research.

References

1. World Health Organization. (n.d.). *Rheumatoid Arthritis*. World Health Organization. Retrieved June 28, 2023, from <https://www.who.int/news-room/fact-sheets/detail/rheumatoid-arthritis>
2. Koda-Kimble MA, & Alldredge BK. Koda-Kimble and Young's Applied Therapeutics: The clinical use of drugs. Tenth Edition. Lippincott Williams & Wilkins. 2013.
3. Dipiro JT, Yee GC, Posey LM, Haines ST, Nolin TD, & Ellingrod VL.
4. Pharmacotherapy: A pathophysiologic approach. McGraw Hill Medical. 2020.
5. Kemenkes RI. Laporan Provinsi Sulawesi Selatan RISKESDAS 2018. Lembaga Penerbit Badan Penelitian Dan Pengembangan Kesehatan. Jakarta. 2019.
6. Arthritis Foundation from <https://www.arthritis.org>.
7. Sriartika VM, Anwar K & Amalia. Evaluation of Side Effects in Rheumatoid Arthritis Patients Using DMARDs at Hospitals in Banjarmasin. J. Pharm. Sci. 2021; 8(2):103.
8. Asmaliani I and Iwo MI. The effect from methanol extract of jackfruit leaves (*Artocarpus heterophyllus* Lam) in rheumatoid arthritis rat induced collagen type II. Der P. Lettre. 2016; 8 (18):180-184.
9. Azizah RN, Emelda A, Asmaliani I, Ahmad I, Fawwaz M. 2022. Total Phenolic, Flavonoids, and Carotenoids Content and Anti-Obesity Activity of Purslane Herb (*Portulaca oleracea* L.) Ethanol Extract. Pharmacogn J. 2022; 14(1):1-6
10. Thao TTP, Tu PTC, Men TT. A Comparative Study on Polyphenol, Flavonoid Content, Antioxidant and Anti-Inflammatory Capacity of Different Solvent Extract from *Portulaca oleracea* in Carrageenan-Induced Paw Edema in Mice. Trop J Nat Prod Res. 2023; 7(10):4152-4159
11. Van Anh NT, Luyen LH. Potential Inhibitory Effects on Human Platelet Aggregation and Blood Coagulation of the Aerial Part of *Portulaca oleracea* L: Trop J Nat Prod Res. 2024;8(1):6001-5.
12. Sohemat AA, Atrooz OM, Farah HS. Erratum: Evaluation of the Anti-inflammatory, Antioxidant, and Protease

- Inhibitory Activity of the Crude Methanol Extract of *Portulaca oleracea* Trop J Nat Prod Res. 2023;7(3):2397-401.
13. Andayani D, Suprihartini E, & Astuti M. Anti-Inflammatory Effect of Ethanol Extract of Purslane (*Portulaca oleracea* L.) on Carrageenin-Induced Mouse Edema. JPSCR. 2018; 3(1):44
 14. Putra RP, Aisyah SI, Nurcholis W. Benefits of Total Phenolic and Flavonoid Content of *Portulaca oleracea* as Antioxidant and Antidiabetic: A Review. Trop J Nat Prod Res. 2023;7(2):2293-2304
 15. Azizah, R.N., Asmaliani, I., Putra, B., & Riskiwati. Antirheumatoid Arthritis Effect of Purslane Herb Extract (*Portulaca oleracea* L.) to Rat (*Rattus norvegicus*) Induced by Complete Freud's Adjuvant'. JGPT. 2019; 11(4):314.
 16. Azizah, Rizqi Nur. Krokot (*Portulaca oleracea* L.) Contemporary Herbal Drinks: MSME Business Opportunities. Solok: Muslim Scholars Education Foundation. 2023.
 17. Bendele, A.M. 2001. Animal Models of Rheumatoid Arthritis. JMNI. 2001; 1(4):379-380
 18. An YH & Martin KL. Handbook of Histology Methods for Bone and Cartilage. Springer Science Business Media. New York. 2003
 19. Dey P. Basic and Advanced Laboratory Techniques in Histopathology and Cytology. Springer Nature Singapore. Singapore. 2018
 20. Uddin MK, Juraimi AS, Hossain MS, Nahar MAU, Ali ME, Rahman MM. Purslane weed (*Portulaca oleracea*): a prospective plant source of nutrition, omega-3 fattyacid, and antioxidant attributed. Sci. World J. 2014; 951019-951019.
 21. Rahimi VB, Ajam F, Rakhshandeh H, Askari VR. A Pharmacological Review on *Portulaca oleracea* L.: Focusing on Anti-Inflammatory, Anti-Oxidant, Immuno-Modulatory and Antitumor Activities. J Pharmacopuncture. 2019; 22(1):7-15.
 22. Zhou YX, Xin HL, Rahman K, Wang SJ, Peng C, Zhang H. *Portulaca oleracea* L.: a review of phytochemistry and pharmacological effects. Biomed Res Int. 2015; 2015: 925631.
 23. Dipiro JT, Yee GC, Posey LM, Haines ST, Nolin TD, & Ellingrod V. Pharmacotherapy A Pathophysiologic Approach 11th Edition. McGraw Hill. America. 2020
 24. Allen DC, & Cameron RI. Histopathology Specimens: Clinical, Pathological and Laboratory Aspects 3rd Edition. Springer International Publishing AG. Switzerland. 2017.
 25. Azizah RN, Emelda A, & Asmaliani I. Potential of the Purslane Plant as an Anti-Obesity Drug Ingredient. Muslim Scholars Education Foundation. SoloK. 2023
 26. Putra B, Azizah RN, Nopriyanti EM. Immunomodulatory Effect of Ethanol Extract of Purslane Herb (*Portulaca oleracea* L.) on Male White Rats (*Rattus norvegicus*) with Parameter Delayed Type Hypersensitivity (DTH). Galenika J.O.P. 2020; 6(1):20-25.
 27. Azizah RN, Putra B, Tobis R. Hypolipidemic Activity Test of Ethanol Extract of Purslane Herb (*Portulaca oleracea* L.) in Obese Rats Using Triglyceride Parameters. As-Syifaa J. 2018; 10(1):66-73.